





- Provide a real life perspective
- Discuss problems
- Discuss an efficient plan
- Review feline otitis

Unique Considerations

- Feline Otitis
 - Easy vs extremely frustrating
- Waxy material is normal
- Tumors are common
- Very Very EASY to make things WORSE!

Step 1

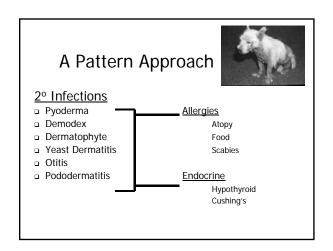

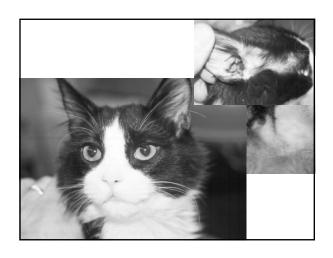

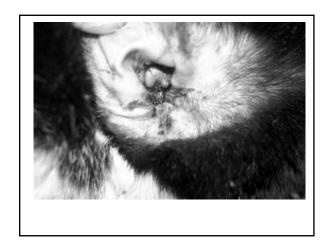





Step 2

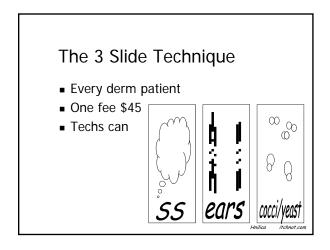

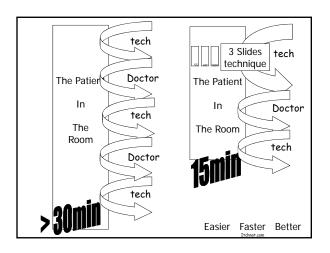

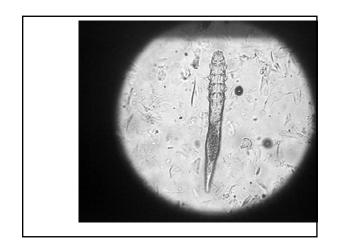

Step 3

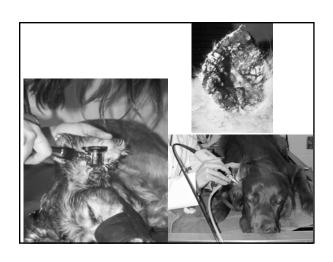



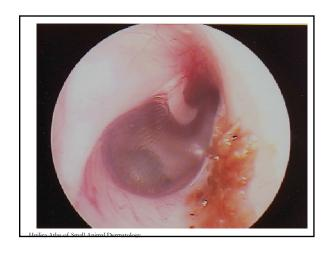

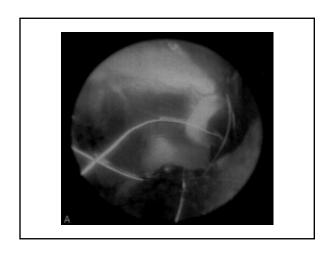

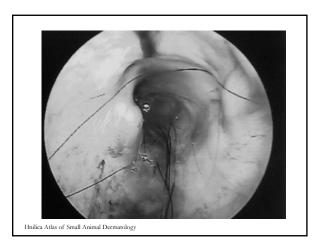

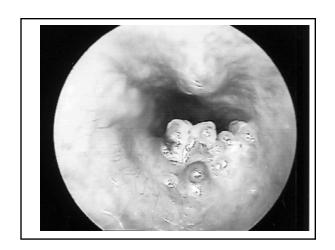

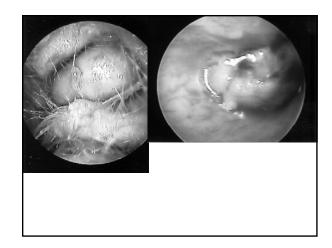



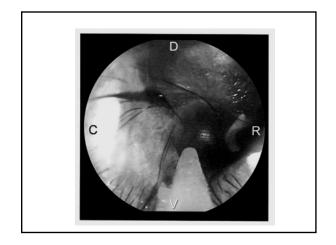

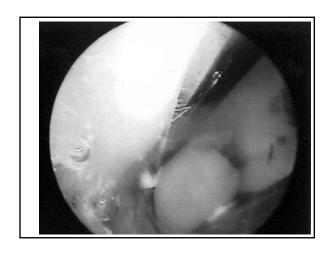

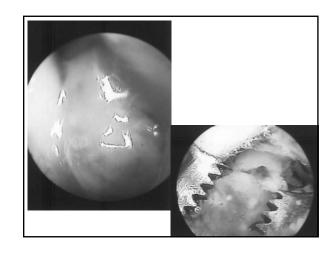

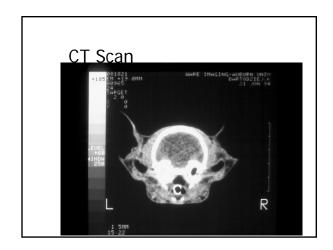

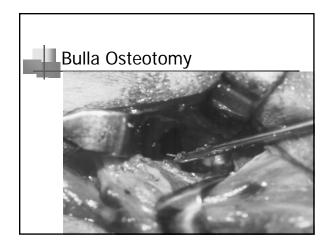

Step 4

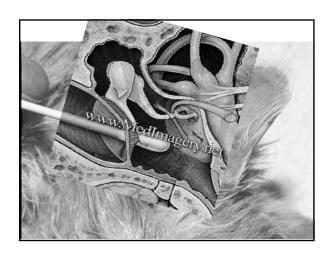







Management of Specific Disorders

- Ear Mites
- Malassezia otitis
- Bacterial otitis
- Pseudomonas otitis
- Allergic otitis
- Otitis media







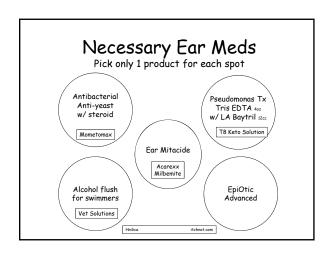



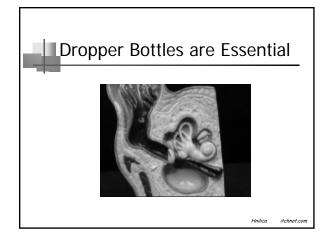

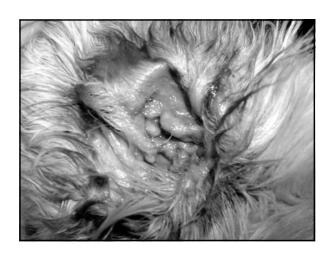

Step 5

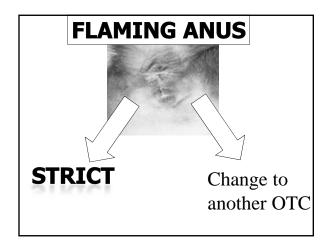

Atopica

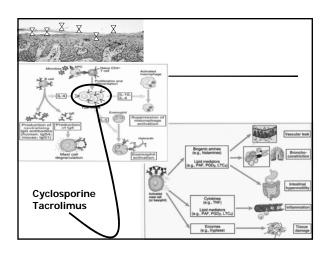

Atopica in Cats

- Currently off Label
- 5-10mg/kg
- Useful for many diseases
- Fewer side effects
- +/- faster response

Atopica in Cats

- Toxo risk
 - "Super absorbers"
 - Titers not useful negative more risky
 - Keep inside to limited exposure
- Felv/FIV negative
- Other infections
- Safer than steroids

Allergy Testing http://www.cvm.ncsu.edu/docs/dermat_allergyclinic.htm

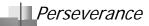

To go on resolutely despite difficulties.

"Salsa"

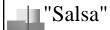

- 3 month old, M, Domestic short hair
- "rescued" from Wal-Mart
- 1 month history of progressive otitis
 - Resistant to topical therapies
 - Concurrent upper respiratory tract infection





























































